

VYŠETŘOVACÍ METODY

II

2019

**Klinika otorinolaryngologie a chirurgie
hlavy a krku 1.LF UK a FN v Motole**



EVROPSKÁ UNIE
Evropské strukturální a investiční fondy
Operační program Výzkum, vývoj a vzdělávání

MŠMT
MINISTERSTVO ŠKOLSTVÍ,
MLÁDEŽE A TĚLOVÝCHOVY

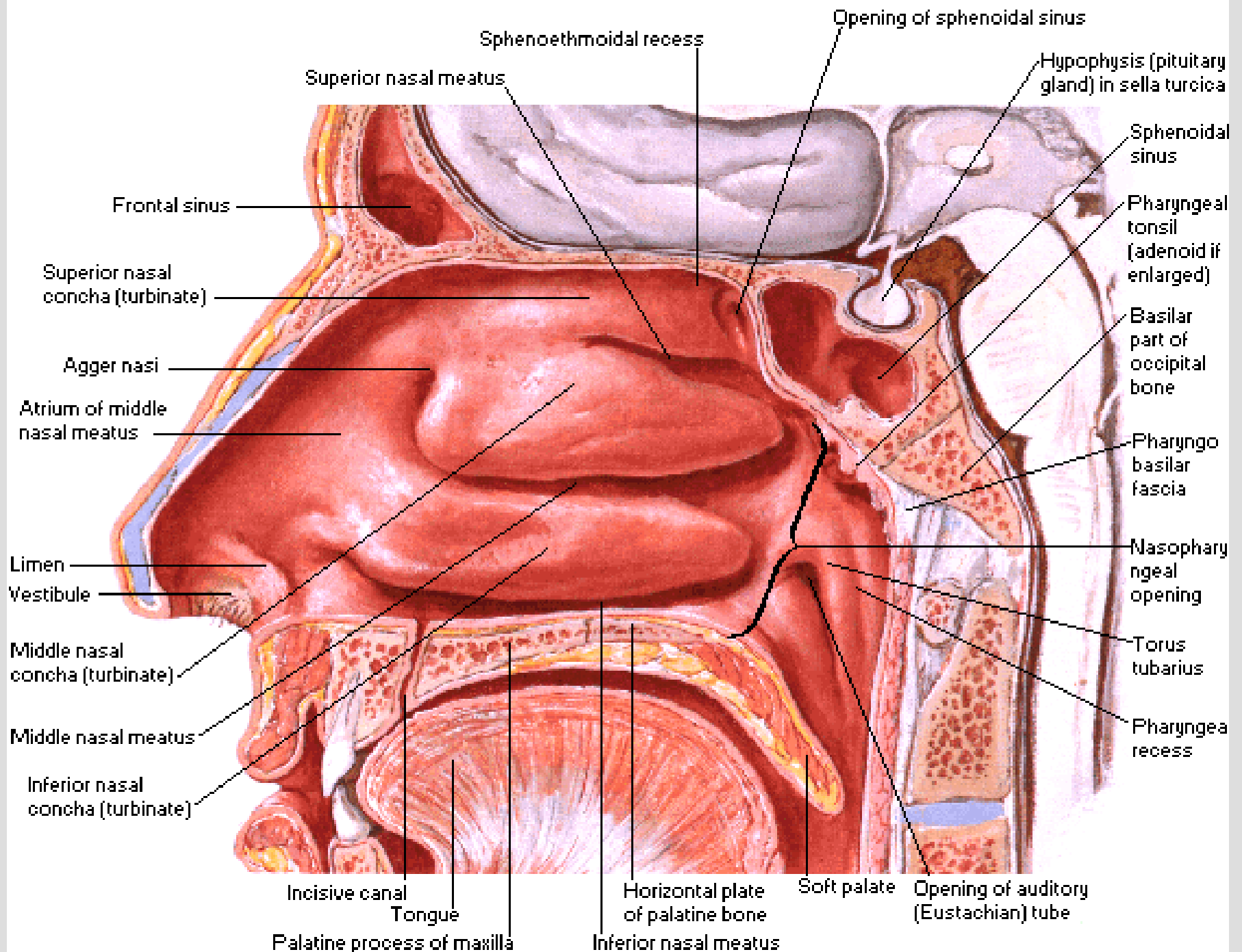

Speculum View

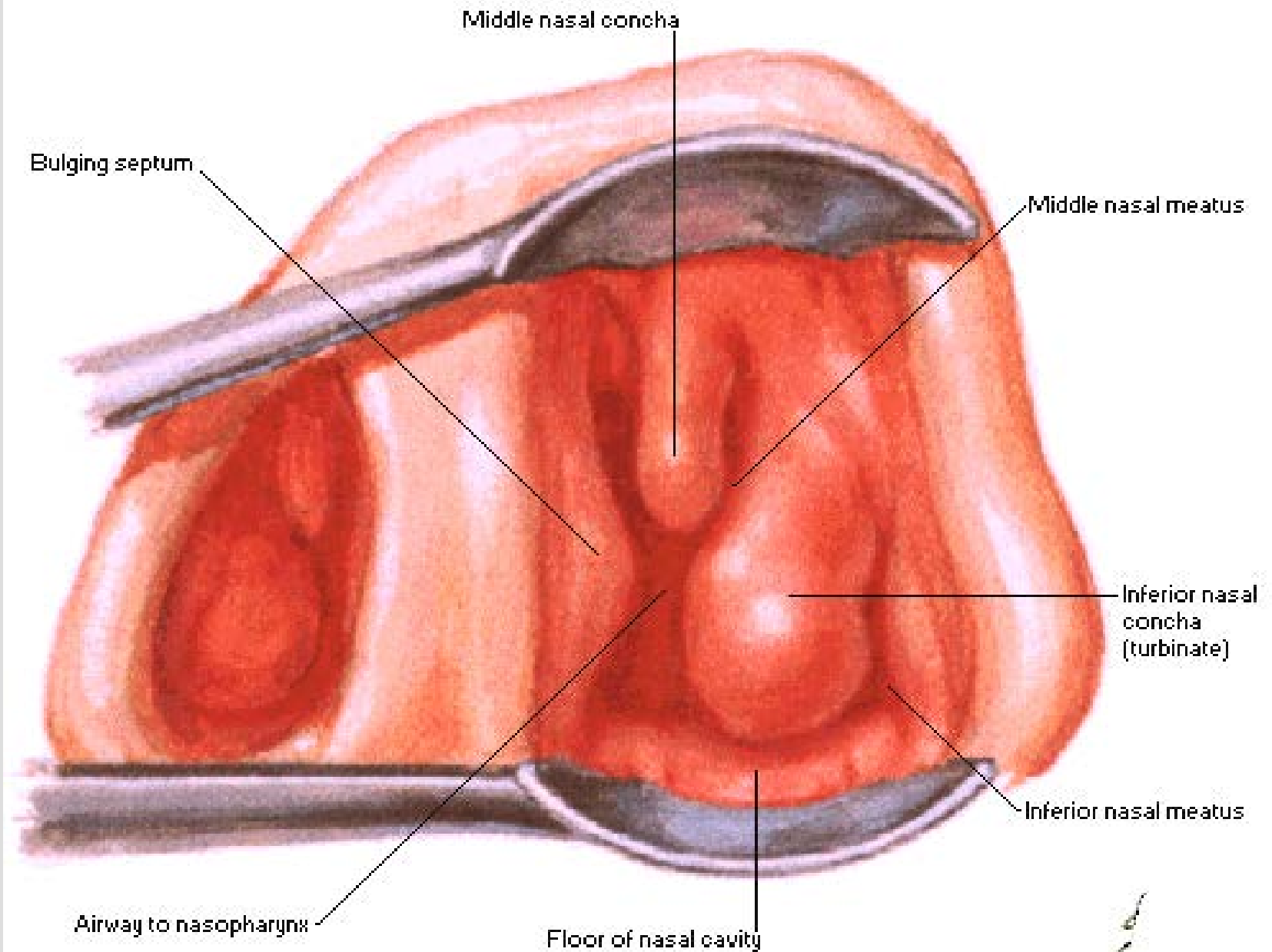

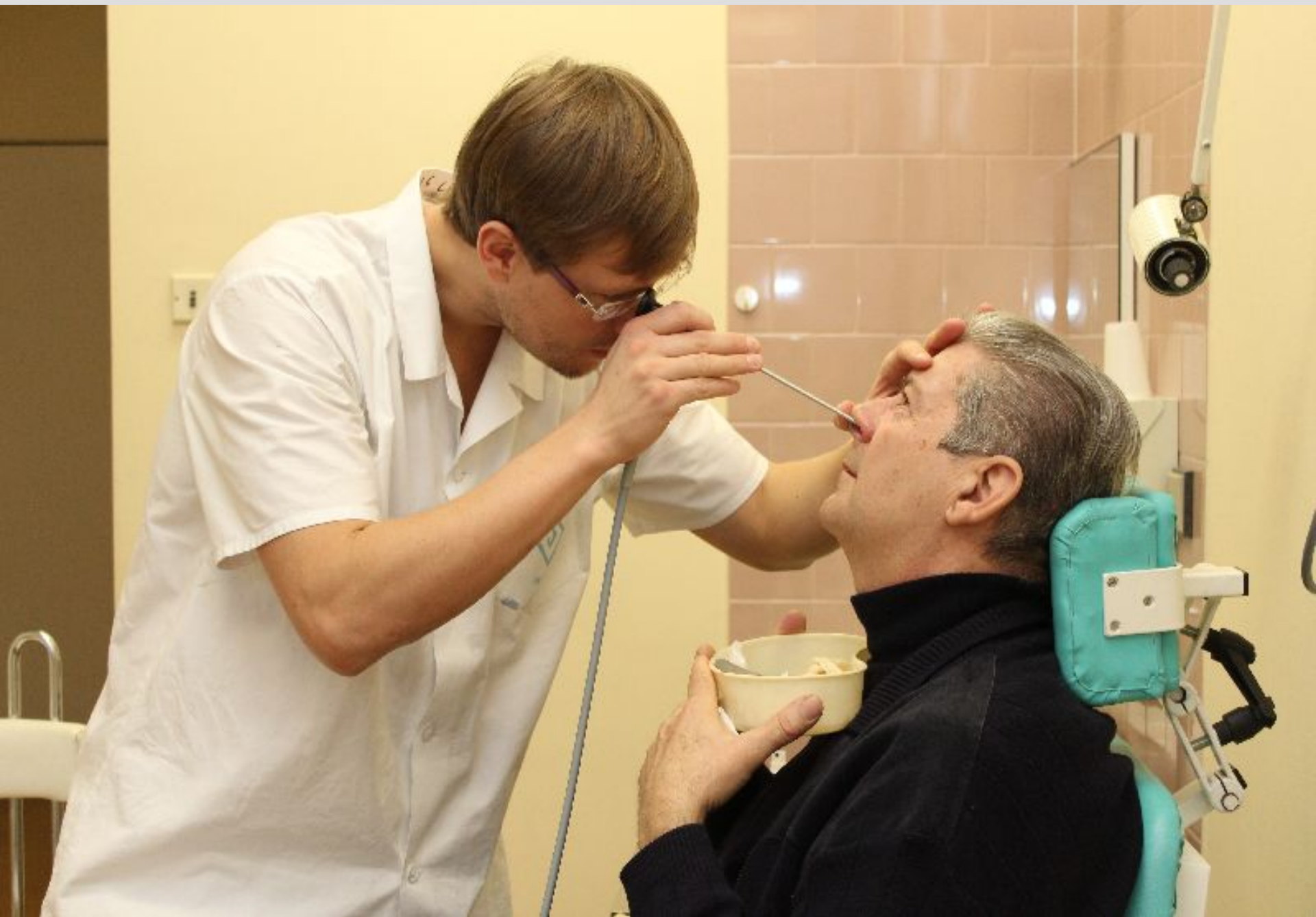

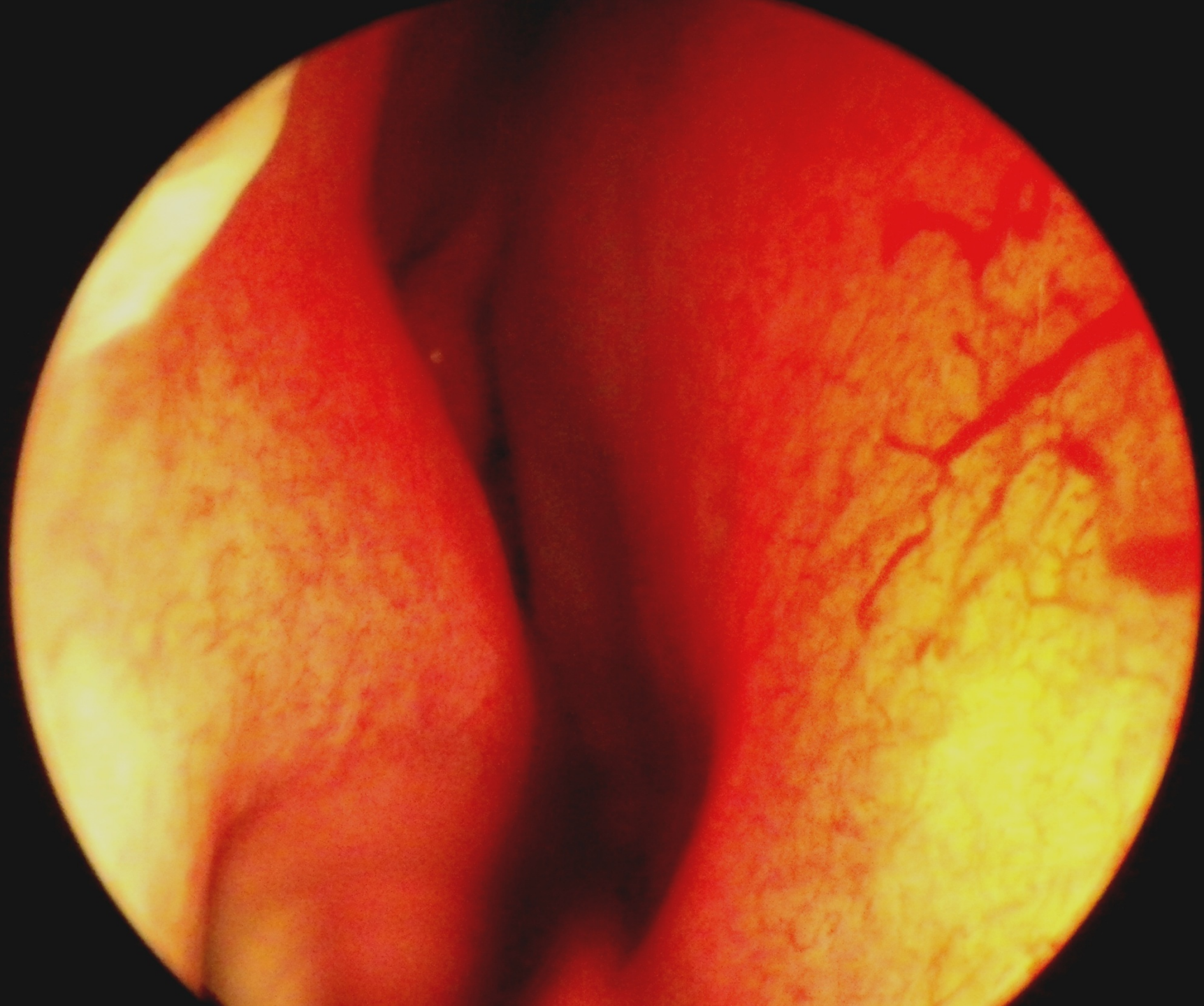

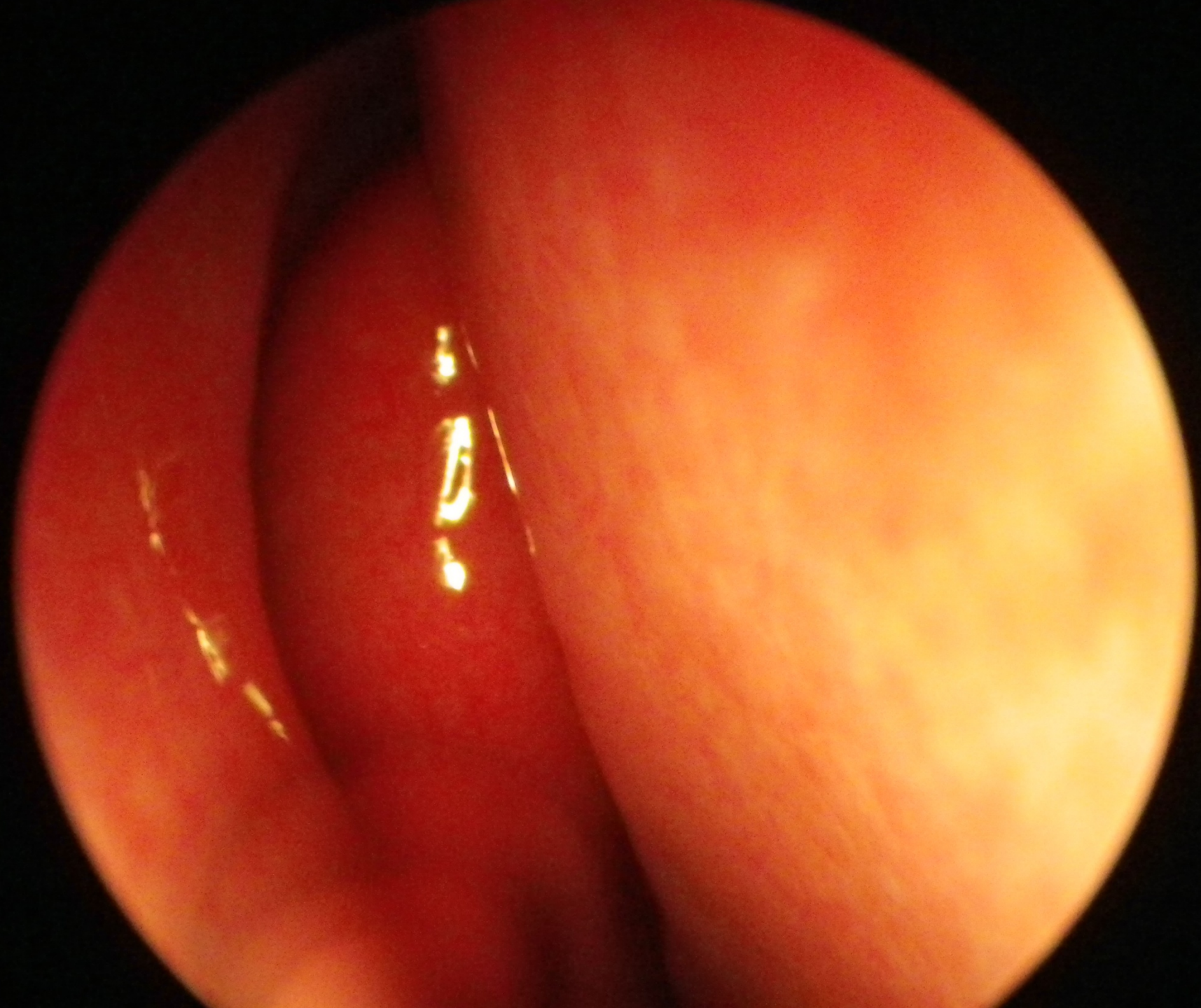

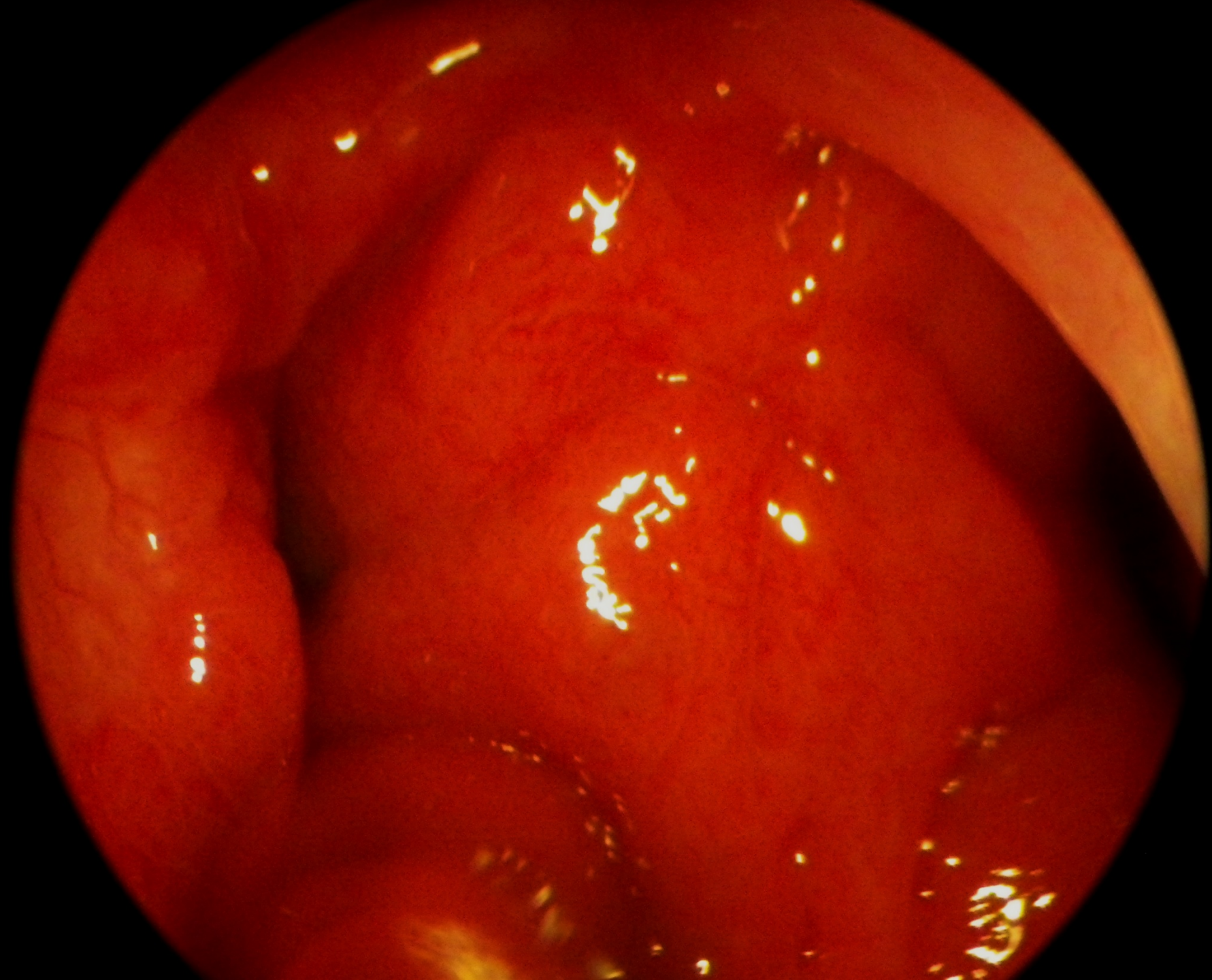

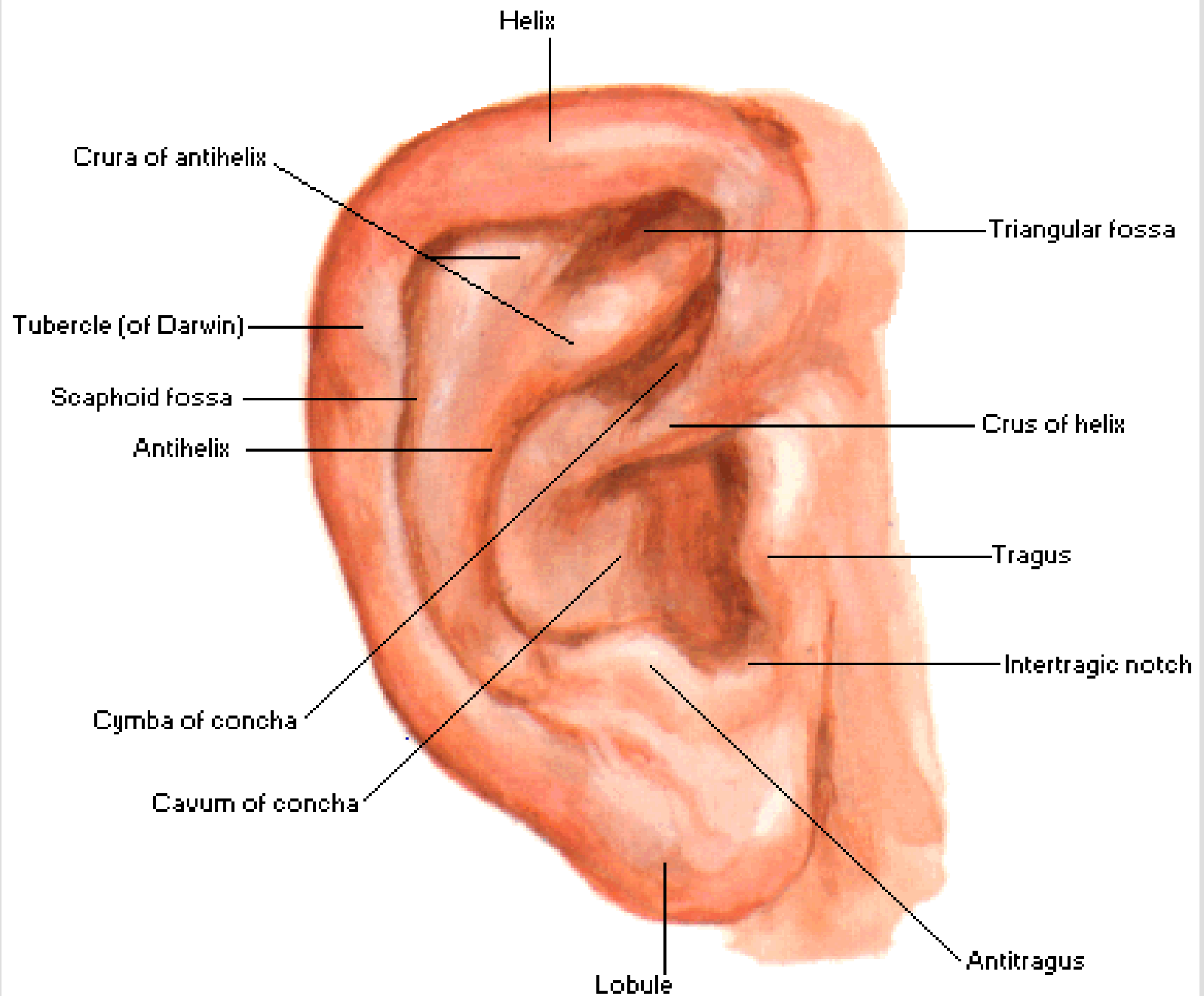

Right Tympanic Membrane



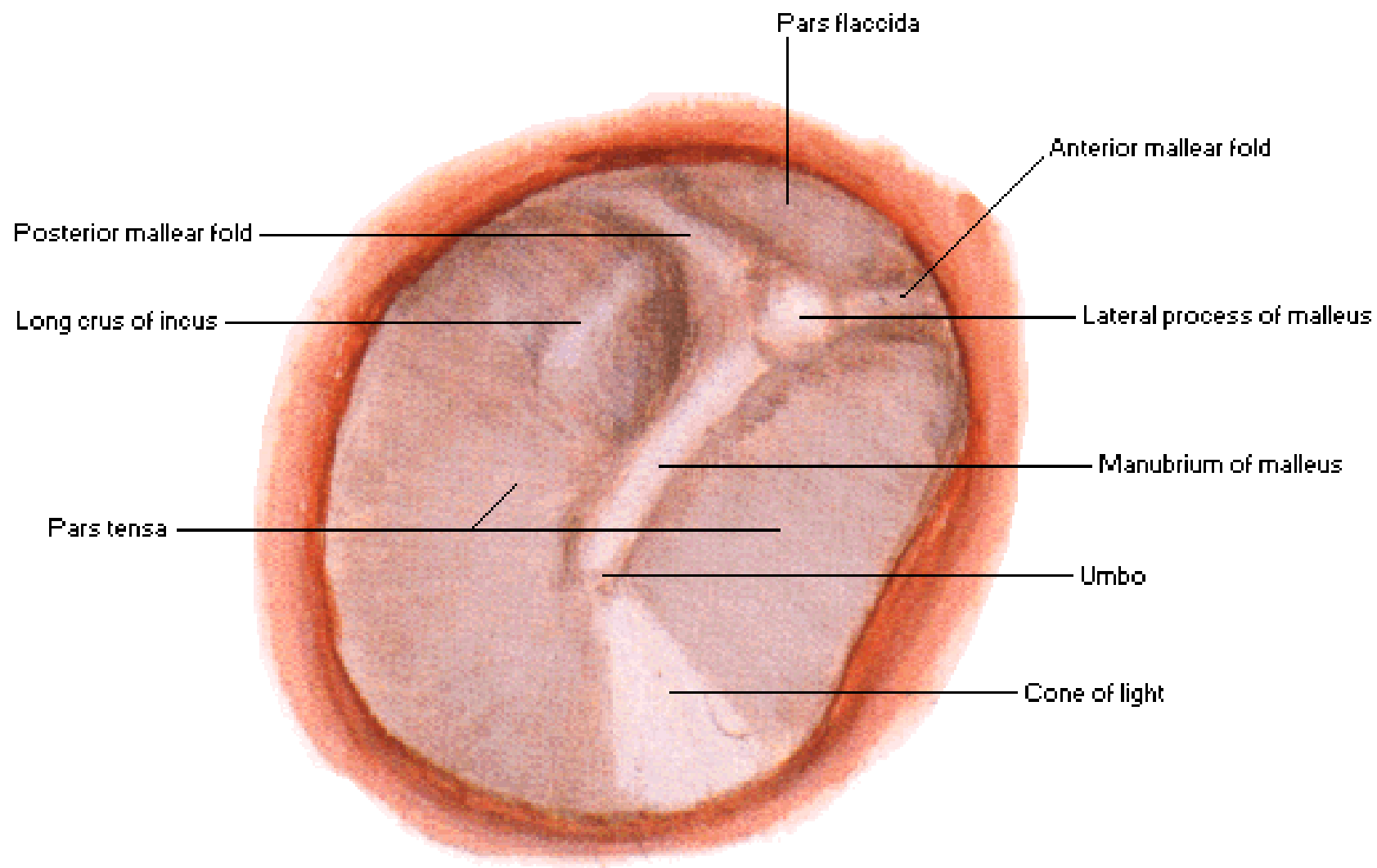

Viewed through speculum

Coronal Oblique Section











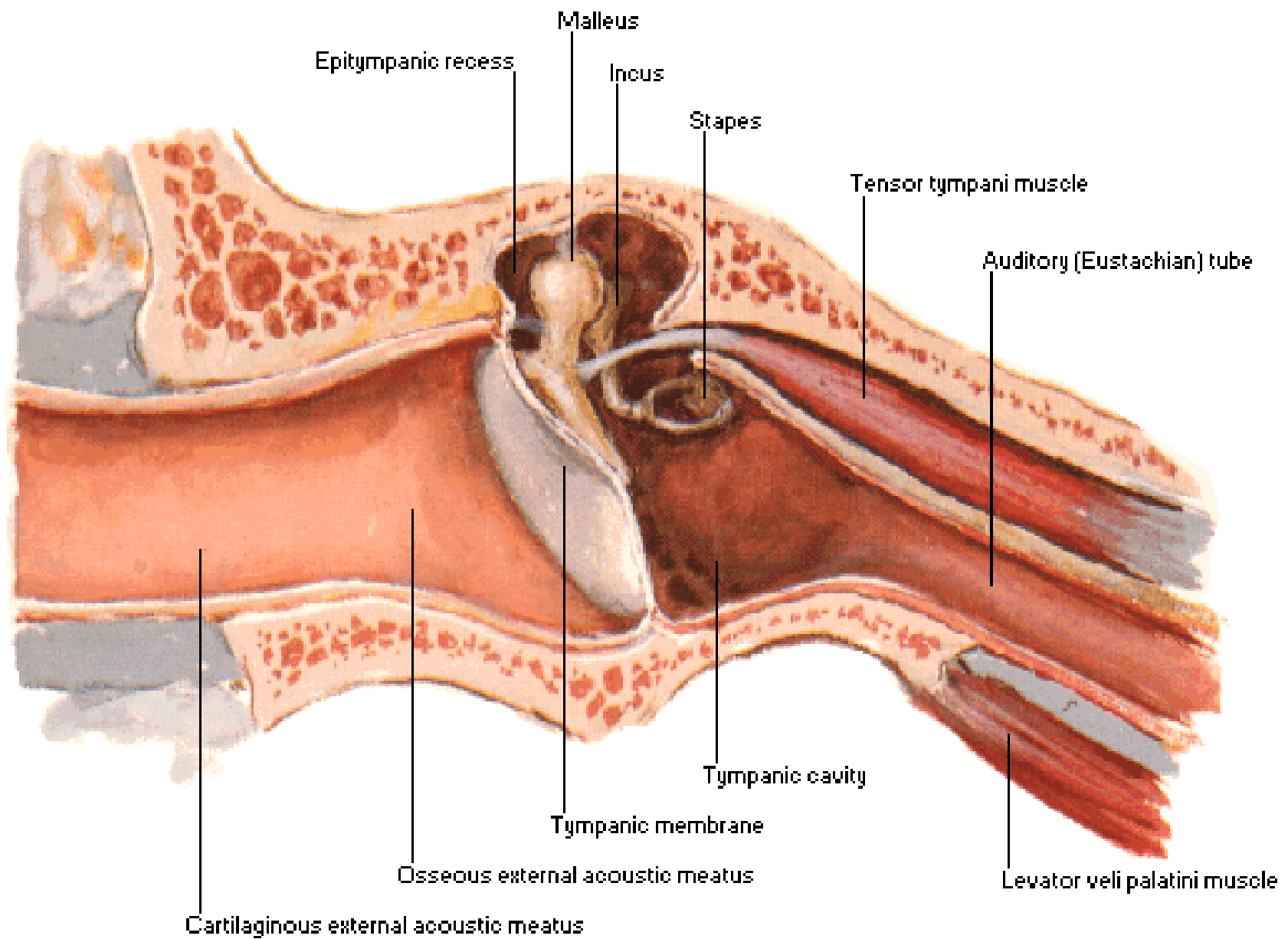

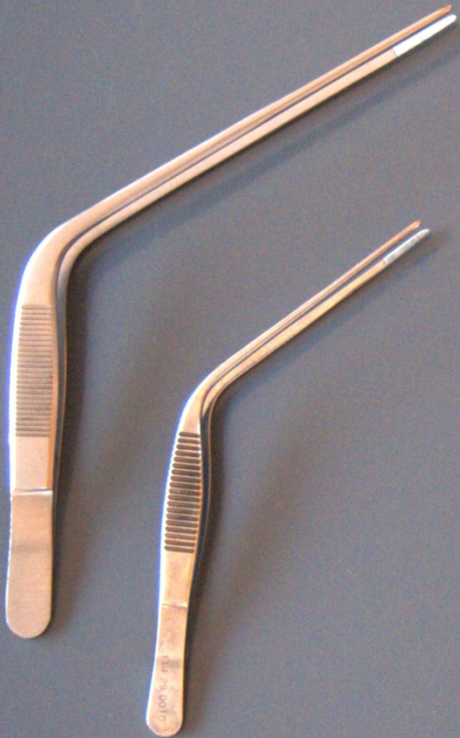

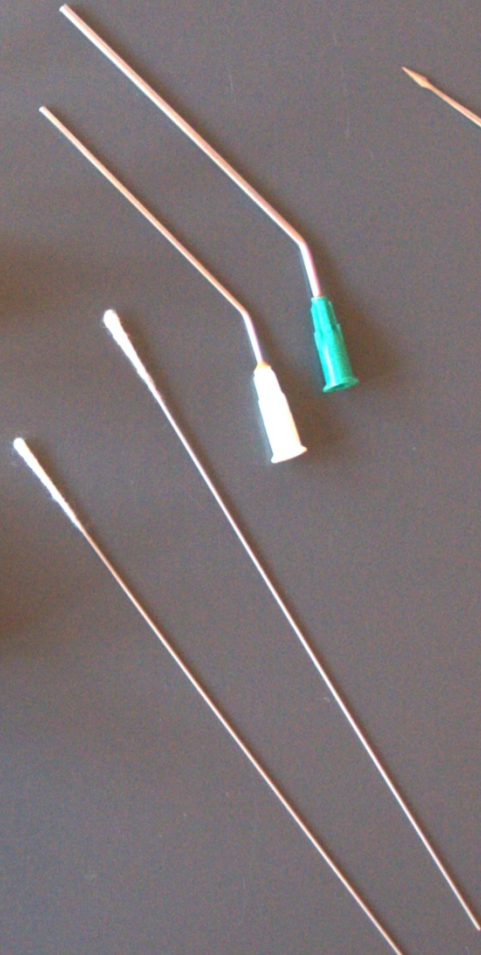

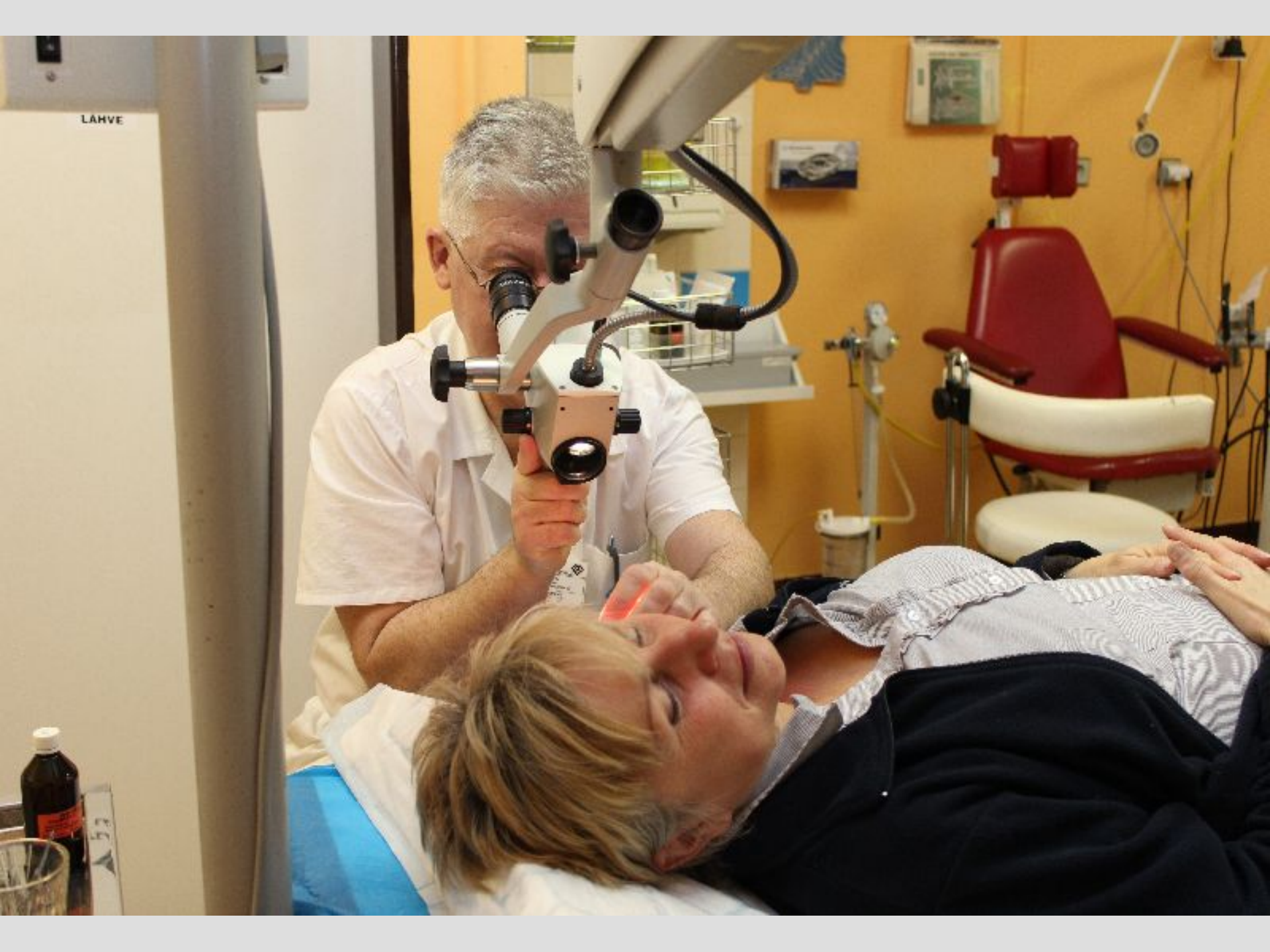

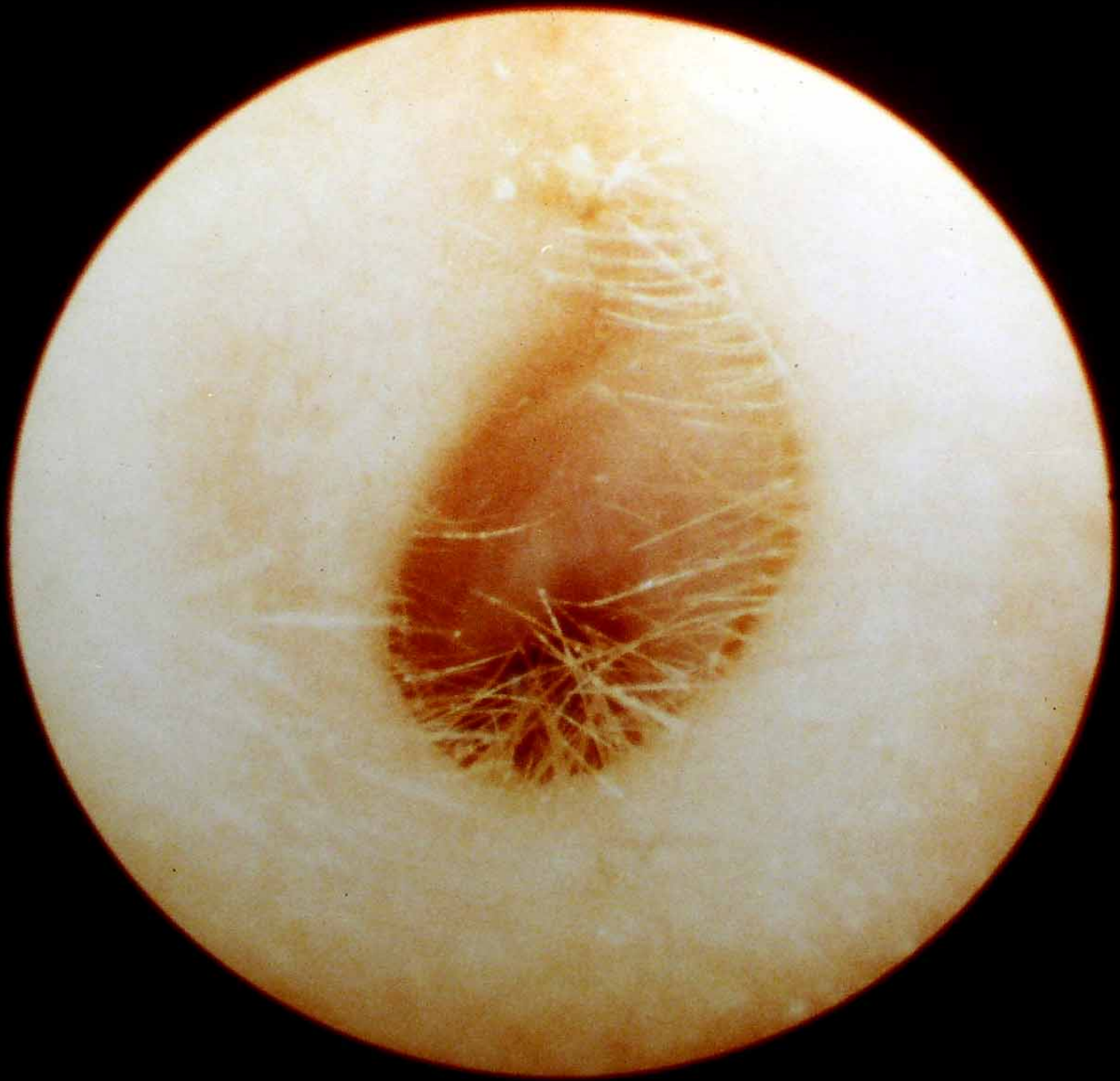

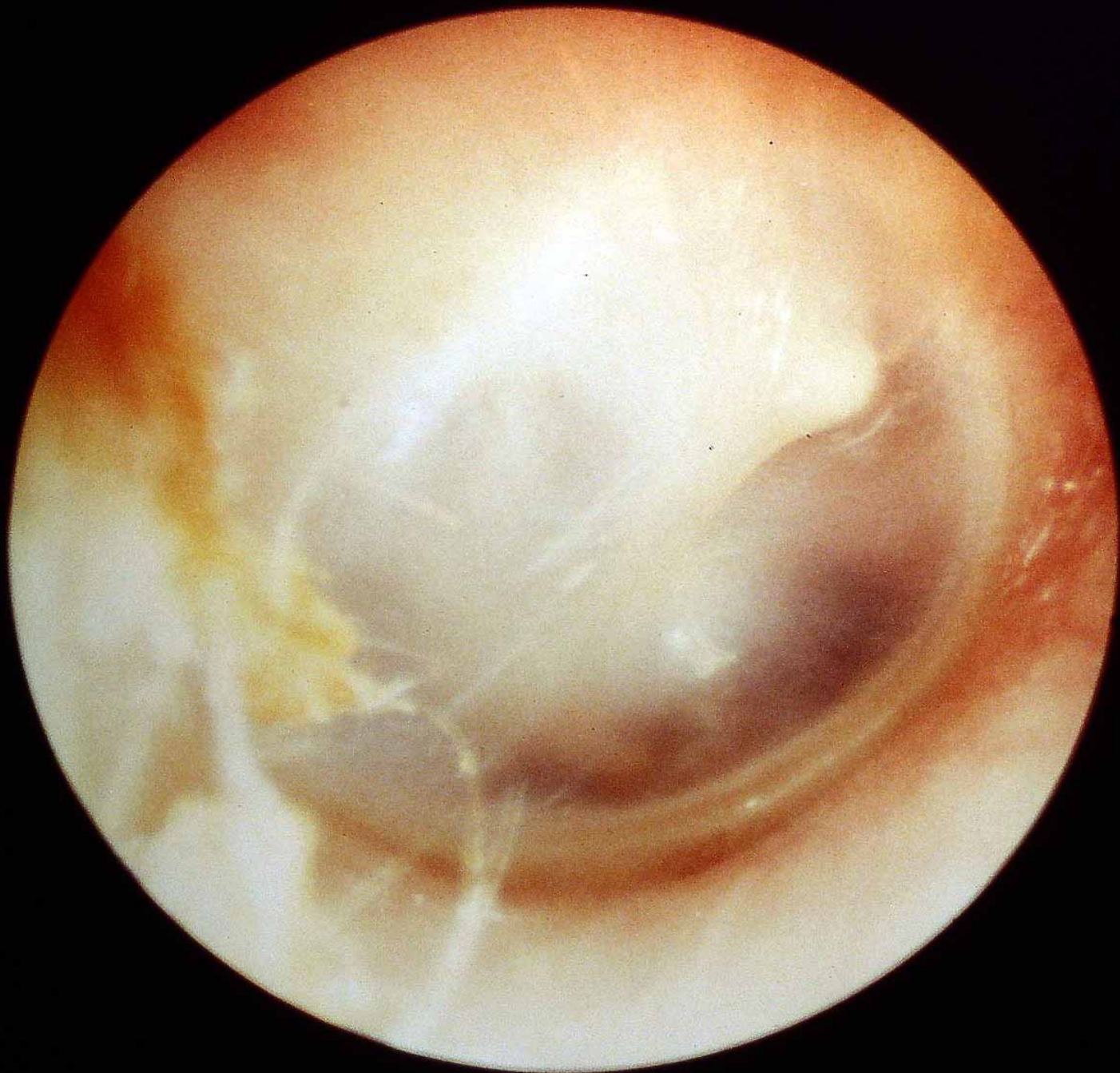

Zdroj: Netter, Atlas of Human Anatomy